






CASO CLÍNICO/CASE REPORT

Generalized Epilepsy in a Patient with **GBJ1** X-Linked Charcot-Marie-Tooth DiseaseEpilepsia Generalizada em Doente com Doença de Charcot-Marie-Tooth Ligada ao X por Mutação do Gene **GBJ1**

 Isabel Monteiro ^{1,*,#},  Joana Jesus-Ribeiro ^{3,#},  Joana B Melo ³,  Francisco Sales ²,  Argemiro Geraldo ¹

1-Serviço de Neurologia / Centro Hospitalar de Coimbra, Coimbra, Portugal

2-Neurologia / Unidade de Monitorização de Epilepsia e Sono Do Centro Hospitalar de Coimbra, Coimbra, Portugal

3-Faculdade de Medicina da Universidade de Coimbra / iCIBR/ CIMAGO; Laboratório de Citogenética e Genómica, Coimbra, Portugal

#-Joint first authors/Co-primeiros autores

DOI: <https://doi.org/10.46531/sinapse/CC/220038/2022>

Informações/Informations:

Caso Clínico, publicado em Sinapse, Volume 22, Número 3, julho-setembro 2022. Versão eletrónica em www.sinapse.pt; Case Report, published in Sinapse, Volume 22, Number 3, July-September 2022. Electronic version in www.sinapse.pt

© Autor (es) (ou seu (s) empregador (es)) e Sinapse 2022. Reutilização permitida de acordo com CC BY-NC. Nenhuma reutilização comercial. © Author(s) (or their employer(s)) and Sinapse 2022. Re-use permitted under CC BY-NC. No commercial re-use.

Keywords:

Charcot-Marie-Tooth Disease/ complications;
Charcot-Marie-Tooth Disease/ genetics;
Epilepsy/genetics;
Mutation/genetics.

Palavras-chave:

Doença de Charcot-Marie-Tooth/complicações;
Doença de Charcot-Marie-Tooth/genética;
Epilepsia/genética;
Mutação/genética.

***Autor Correspondente / Corresponding Author:**

Isabel Rovisco Correia Gonçalves Monteiro
Rua de Campo, n.º 436
S. Gens, Fafe
4820-654 Fafe, Portugal
isabelroviscomonteiro@hotmail.com

Recebido / Received: 2022-05-13

Aceite / Accepted: 2022-08-05

Publicado / Published: 2022-10-20

Abstract

Charcot-Marie-Tooth (CMT) disease is an inherited neuropathy known for its genetic and phenotypic heterogeneity. Although unusual, the involvement of the central nervous system (CNS) has also been reported, including epilepsy.

A 23-year-old man who at the age of 8 started to develop a gait disturbance. His neurological examination revealed distal weakness, muscular atrophy of the four limbs and decreased deep tendon reflexes. The electromyogram and nerve conduction study revealed a chronic symmetric axonal sensorimotor polyneuropathy. Next generation gene panel sequencing identified a hemizygous variant on *GJB1* gene (c.547C>T, p.R183C) consistent with X-linked CMT. At the age of 21, he developed recurrent unprovoked tonic-clonic seizures. An electroencephalogram was consistent with a generalized epilepsy.

The association of CMT disease with epilepsy is rare. *GJB1* encodes the gap junction protein connexin32, which is expressed primarily in Schwann cells of peripheral nerves but also in oligodendrocytes and certain neuronal populations, possibly explaining the CNS manifestations.

Resumo

A doença de Charcot-Marie-Tooth (CMT) é uma neuropatia hereditária reconhecida por sua heterogeneidade genética e fenotípica. Embora incomum, também há relatos do envolvimento do sistema nervoso central (SNC), incluindo epilepsia.

Homem de 23 anos que aos 8 anos se apresenta com alterações da marcha. Ao exame neurológico apresentava fraqueza muscular distal, atrofia dos quatro membros e hiporreflexia generalizada. O eletromiograma e estudo de condução nervosa revelaram sinais de polineuropatia sensitivo-motora axonal simétrica crónica. O estudo genético identificou uma variante hemizigótica no gene *GJB1* (c.547C>T, p.R183C) consistente com CMT ligada ao X. Aos 21 anos, desenvolveu crises tónico-clónicas recorrentes, não provocadas. O eletroencefalograma foi compatível com epilepsia generalizada.

A associação da doença CMT com epilepsia é rara. O gene *GJB1* codifica a proteína conexina32, que é expressa principalmente nas células de Schwann dos nervos periféricos, mas também nos oligodendrócitos e determinadas populações neuronais, possivelmente explicando as manifestações do SNC.

Introduction

Charcot-Marie-Tooth (CMT) disease encompasses a variety of inherited neuropathies, affecting 1 in 2500 patients.¹⁻³ It is primarily an autosomal dominant disease, most often caused by a duplication in the peripheral myelin protein-22 gene (*PMP22*).⁴ However, shortly after the first descriptions of CMT, an affected family having X-linked inheritance was reported.⁵ It is now known that the X-linked pattern of CMT (CMTX) is the second most common form.⁶ Affected males who are hemizygous for the mutation have moderate to severe clinical manifestations, showing onset of symptoms in early childhood, while heterozygous females are usually less affected, with mild clinical signs, probably due to random X-inactivation.^{2,7}

CMT disease has a marked genetic and phenotypic heterogeneity.⁸ It typically affects both motor and sensory peripheral nerves, enclosing demyelinating and axonal forms.¹ Although unusual, the involvement of the central nervous system (CNS) has also been reported, including epilepsy.^{1,2,9,10} The association of CMT disease with epilepsy is rare, and most of the published cases are related to *PMP22* gene duplications in CMT1A subtype. Its underlying mechanisms are still unknown.^{1,2}

We describe the case of a patient diagnosed with CMTX affecting *GJB1* gene in middle childhood, who also developed generalized epileptic seizures. We aim to contribute to unravel the clinical pleomorphism of CMT disease and specifically delineate the neurological spectrum of *GJB1*.

Case Report

A 23-year-old male, son of healthy and non-consanguineous parents, that at the age of 8 started to develop a gait disturbance with frequent drops and muscle weakness in lower legs. Regarding clinical background, the patient was born with 39 weeks after a pregnancy and a natural childbirth with no complications. His psychomotor development was considered normal. The neurological examination revealed a weakness of the distal muscles of upper and lower limbs (Medical Research Council Scale for muscle strength: bilateral wrist extensors – grade 4/5, bilateral wrist flexors – grade 4/5; bilateral finger extension – grade 4/5; bilateral finger abduction – grade 4/5; bilateral leg flexion /extension - grade 4/5; bilateral ankle dorsiflexors – grade 2/5; bilateral plantar flexion – grade 3/5; bilateral ankle invertors/evertors – grade 4/5)¹¹. Atrophy was observed in the intrinsic hand muscles, especially the thenar muscles

of the thumb, as well as in the distal leg muscles. Deep tendon reflexes were decreased. Plantar responses were flexor. There was a mild postural tremor of the upper limbs. The remaining neurologic examination was unremarkable, namely no ataxia or sensory impairment were observed. The patient had *cavus* feet, but no other skeletal deformations, like scoliosis. The motor deficits remained stable, with a mild to moderate gait disability.

Regarding complementary diagnostic exams, routine laboratory tests were normal. The electrophysiological findings were consistent with a chronic, symmetrical sensorimotor axonal polyneuropathy with greater involvement of the distal segments of the lower limbs. In lower limbs, motor conduction velocity was reduced (35.3 m/s), distal motor latency was within the norm, and the distal compound muscle action potential (CMAP) were reduced in amplitude and slightly dispersed. Sensory conduction velocities were also reduced both in the upper (36.9 m/s, median nerve) and lower limbs (33.7 m/s, sural nerve). Sensory nerve action potentials (SNAP) of the superficial peroneal nerve were absent bilaterally and decreased in the upper limbs. Electromyography examination showed signs of chronic denervation with muscle unit potentials of increased amplitude and duration, with greater involvement of distal muscles. Signs of ongoing denervation such as fibrillation potentials were also described. Next generation targeted gene panel sequencing, with 277 genes and a mean depth coverage of 377x, identified a hemizygous, missense variant on *GJB1* (c.547C>T, p.R183C), classified as pathogenic. His parents were not available for genetic study.

At the age of 21, he developed recurrent unprovoked tonic-clonic seizures, both awake and asleep, with no specific time pattern. He had no memory for the events, and he denied any subjective symptoms preceding the events compatible with an aura. Myoclonic jerks were not perceived. No seizure precipitants were identified, such as sensitivity to flashing lights, sleep deprivation or fatigue, nor other stressors namely high altitude, intense exercise, febrile illness, or hyperventilation. Regarding clinical background, there was no history of previous febrile seizures, head trauma, CNS infection or family history of epilepsy. An electroencephalogram (EEG) showed generalized 3-4Hz polyspike/ spike-and-slow-wave complexes, consistent with a generalized epilepsy (**Fig. 1**). During intermittent photic stimulation (IPS), there was no photoparoxysmal response. A brain magnetic resonance imaging (MRI) - 1.5 Tesla with a dedicated protocol for epilepsy excluded any structural abnormalities. Further investigation, including with metabolic

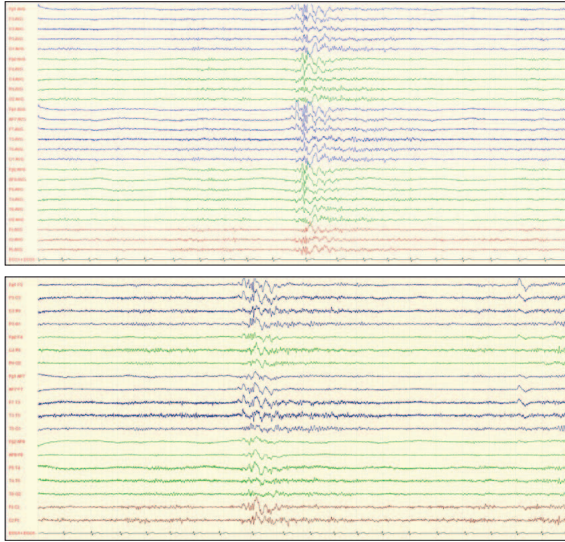

Figure 1. Interictal EEG: Generalized 3-4Hz polyspike/spike-and-slow-wave complexes, with a bifrontal amplitude maximum, superimposed on a normal EEG background (Common average reference, 20 mm/sec, 120 μ V/cm, HFF: 70 Hz, LFF: 1,0Hz)

tests and cerebrospinal fluid examination were normal. He was then treated with levetiracetam 500 mg twice a day, with seizure-freedom for a follow-up period of 2 years.

Subject has given his written informed consent to publish this case report.

Discussion

In this case report, we describe a patient with a clinical presentation of a symmetric sensorimotor polyneuropathy with intermediate conduction velocities in the 1st decade of life, compatible with CMTX resultant from a *GJB1* mutation, who posteriorly fulfil the diagnostic criteria for a generalized epilepsy (recurrent unprovoked generalized tonic-clonic seizures, EEG with generalized epileptiform discharges and a normal brain MRI). This association, to the best of our knowledge, has not been reported before.

More than 400 different mutations have been described in *GJB1*, which encodes the gap junction protein connexin32 (Cx32).^{6,12,13} Cx32 is composed by 4 transmembrane domains that link 2 extracellular loops and 1 intracellular loop as well as intracellular N- and C-terminal domains.^{7,14} It is expressed primarily in Schwann cells of peripheral nerves, playing an important role in the homeostasis of myelinated axons.^{1,7,15} In the presence of a mutation, most of them being missense, Cx32 fails to form functional gap junction channels, or lead to channels with altered gating properties.^{16,17} The reported

rare missense variant, located at exon 2, affects the 2nd extracellular loop of the Cx32, and has previously been reported in CMTX affected patients.^{7,17} The R183C variant is a non-conservative amino acid substitution, which is likely to impact secondary protein structure as these residues differ in polarity, charge, size, and other properties.^{7,17} This substitution occurs at a position that is conserved across species and in silico analysis predicts this variant as probably damaging to protein structure/function. Multiple missense variants at the same codon (R183H/S/P) and in nearby residues have been reported in Human Gene Mutation Database in association with *GJB1*-related disorders,¹⁸ supporting the functional importance of this region of the protein.

Besides the classic presentation with neuropathy, involvement of CNS has also been reported in clinical phenotypes of patients with CMT disease, including cognitive impairment, pyramidal signs, ataxia, and cerebral white matter abnormalities.^{1,2,8,9,14,19–22} Particularly for *GJB1* disorders, SNC manifestations can appear as fixed abnormalities or acute, self-limited and recurrent episodes of transient neurologic dysfunction (especially upper motor neuron weakness and dysarthria), known as stroke-like episodes, that may occur after a metabolic stress (Abrams, 2020; Panas *et al*, 2001; Paulson *et al*, 2002; Srinivasan *et al*, 2008 Wilmshurst and Ouvrier, 2011). Panas *et al* (2001) reported that EEG recordings during these episodes showed moderate diffuse slowing.¹⁴ Only a few reports have described the association between epilepsy and CMT disease. Both focal, without a consistent topography^{1,2,9}, and generalized epilepsy¹⁰ have been reported. Myoclonic epilepsy in combination with peroneal muscular atrophy was first described by Smith *et al* (1978). Posteriorly, Routsonis *et al* (1984) studied a Greek family with CMT peroneal muscular atrophy, in which some affected members had epilepsy. Epilepsy with myoclonic seizures can be associated to CMT1A with duplication of *PMP22* gene.¹⁰ Intractable generalized tonico-clonic seizures were also described in an 11-year-old patient with CMT1A due to *PMP22* gene duplication.¹⁰ Abid *et al* (2014) reported a patient who suffered from a hereditary neuropathy type CMT1A with a duplication of the *PMP22* and temporal lobe epilepsy.²

The underlying pathophysiologic mechanism of CNS manifestations, including epilepsy, is not completely understood.¹⁵ However, CNS dysfunction in CMT1A is supposedly related to the expression of *PMP22* mRNA and its protein in the CNS.^{21,24} Furthermore, Cx32 is also expressed in oligodendrocytes and certain neuronal

populations.^{2,14,16,23} Loss of functional Cx32 gap junction channels within CNS could lead to increased susceptibility to abnormalities of the intercellular exchange of ions and small molecules.^{16,23} Central involvement in CMTX was proved by slowing of central conduction in brainstem auditory evoked responses.²⁵ Central myelin involvement may be related to altered oligodendrocyte function or to the role of the *GJB1* gene during CNS development.¹⁴ It is still controversial whether epilepsy in CMT patients are a part of the same phenotypic spectrum or a random epiphenomenon.^{1,2,10} Careful genotype/phenotype correlations have revealed a far greater complexity in CMT disease than previously thought. In the cases reported in the literature, exhaustive analyses of the patients and their families were performed to discard the possibility of two different entities occurring together.^{1,2,10} Likewise, the hypothesis of a coexisting disease was also extensively analysed in our patient, but a genetic generalized epilepsy (mono or polygenic) remains a possibility.

To conclude, we report an association of generalized epilepsy and CMTX due to *GJB1* mutation that has not been reported in the literature, to the best of our knowledge. Our case is in concordance with current literature supporting epilepsy as a possible CNS manifestation of CMT disease. Further studies are still needed to confirm this hypothesis and explain in detail its pathophysiological mechanisms. Elucidating the clinical manifestations of *GJB1* mutation in both peripheral and central nervous system is important not only for a prompt clinical diagnosis but also for the development of targeted treatments in the future. ■

Contributorship Statement / Declaração de Contribuição

IM and JJR: Conception, drafting the article and final approval of the version to be submitted.

JM and FS: Critical review and final approval of the version to be submitted.

AG: Critical review with intellectual contribution and final approval of the version to be submitted.

Responsabilidades Éticas

Conflitos de Interesse: Os autores declaram a inexistência de conflitos de interesse na realização do presente trabalho.

Fontes de Financiamento: Não existiram fontes externas de financiamento para a realização deste artigo.

Confidencialidade dos Dados: Os autores declaram ter seguido os protocolos da sua instituição acerca da publicação dos dados de doentes.

Consentimento: Consentimento do doente para publicação obtido.

Proveniência e Revisão por Pares: Não comissionado; revisão externa por pares.

Ethical Disclosures

Conflicts of Interest: The authors have no conflicts of interest to declare.

Financing Support: This work has not received any contribution, grant or scholarship.

Confidentiality of Data: The authors declare that they have followed the protocols of their work center on the publication of data from patients.

Patient Consent: Consent for publication was obtained.

Provenance and Peer Review: Not commissioned; externally peer reviewed.

References / Referências

- Piantino JA, Torres A. Myoclonic seizures in a patient with Charcot-Marie-Tooth disease. *Pediatr Neurol.* 2007;36:118-20. doi: 10.1016/j.pediatrneurol.2006.09.006.
- Abid I, Kamoun F, Boubaker C, Delague V, Triki C. Epilepsy in patients with Charcot Marie Tooth disease: Phenotypic spectrum or two different diseases? *J Pediatr Epilepsy.* 2014;3:121-5.
- Chance PF, Bird TD. Charcot-Marie-Tooth disease and other inherited neuropathies. *Harrisons Princ Intern Med.* 2005;16:2510.
- Rossor AM, Polke JM, Houlden H, Reilly MM. Clinical implications of genetic advances in Charcot-Marie-Tooth disease. *Nat Rev Neurol.* 2013;9:562-71. doi: 10.1038/nrneurol.2013.179.
- Herringham WP. Muscular atrophy of the peroneal type affecting many members of a family. *Brain.* 1888;11:230-6.
- Bergoffen J, Scherer SS, Wang S, Scott MO, Bone LJ, Paul DL, et al. Connexin mutations in X-linked Charcot-Marie-Tooth disease. *Science.* 1993;262:2039-42. doi: 10.1126/science.8266101.
- Bone LJ, Deschênes SM, Balice-Gordon RJ, Fischbeck KH, Scherer SS. Connexin32 and X-linked charcot-marie-tooth disease. *Neurobiol Dis.* 1997;4:221-30.
- Chanson JB, Echaniz-Laguna A, Blanc F, Lacour A, Ballonzoli L, Kremer S, et al. Central nervous system abnormalities in patients with PMP22 gene mutations: a prospective study. *J Neurol Neurosurg Psychiatry.* 2013;84:392-7. doi: 10.1136/jnnp-2012-303725.
- Routsonis K, Georgiadis G. Peroneal muscular atrophy and epilepsy with cerebellar ataxia and choreoathetosis in the same family. *J Neurol Sci.* 1984;64:161-73.
- Tsao CY. Intractable epilepsy, audio-visual hallucinations and Charcot-Marie-Tooth disease 1A in an African-American boy. *Clin EEG Neurosci.* 2011;42:206-8. doi: 10.1177/155005941104200312.
- Compston A. Aids to the investigation of peripheral nerve injuries. Medical Research Council: Nerve Injuries Research Committee. His Majesty's Stationery Office: 1942; pp. 48 (iii) and 74 figures and 7 diagrams; with aids to the examination of the peripheral nervous. *Brain.* 2010;133:2838-44. doi: 10.1093/brain/awq270.
- Hong YB, Park JM, Yu JS, Yoo DH, Nam DE, Park HJ, et al. Clinical characterization and genetic analysis of Korean patients with X-linked Charcot-Marie-Tooth disease type 1. *J Peripher Nerv Syst.* 2017;22:172-81. doi: 10.1111/jns.12217.
- Lu YY, Lyu H, Jin SQ, Zuo YH, Liu J, Wang ZX, et al. Clinical and Genetic Features of Chinese X-linked Charcot-Marie-Tooth Type 1 Disease. *Chin Med J.* 2017 ;130:1049-54. doi: 10.4103/0366-6999.204925.
- Panas M, Kalfakis N, Karadimas C, Vassilopoulos D. Episodes of generalized weakness in two sibs with the C164T mutation of the connexin 32 gene. *Neurology.* 2001;57:1906-8. doi: 10.1212/wnl.57.10.1906.
- Wang Y, Yin F. A review of X-linked Charcot-Marie-Tooth disease. *J Child Neurol.* 2016;31:761-72. doi: 10.1177/0883073815604227.
- Srinivasan J, Leventer RJ, Kornberg AJ, Dahl HH, Ryan MM. Central nervous system signs in X-linked Charcot-Marie-Tooth disease after hyperventilation. *Pediatr Neurol.* 2008;38:293-5. doi: 10.1016/j.pediatrneurol.2007.12.003.

17. Hahn AF, Ainsworth PJ, Bolton CF, Bilbao JM, Vallat JM. Pathological findings in the x-linked form of Charcot-Marie-Tooth disease: a morphometric and ultrastructural analysis. *Acta Neuropathol.* 2001;101:129-39. doi: 10.1007/s004010000275.
18. Stenson PD, Mort M, Ball E V, Shaw K, Phillips AD, Cooper DN. The Human Gene Mutation Database: building a comprehensive mutation repository for clinical and molecular genetics, diagnostic testing and personalized genomic medicine. *Hum Genet.* 2014;133:1-9.
19. Thomas PK, Marques W Jr, Davis MB, Sweeney MG, King RH, Bradley JL, et al. The phenotypic manifestations of chromosome 17p11. 2 duplication. *Brain.* 1997;120:465-78. doi: 10.1093/brain/120.3.465.
20. Wilmshurst JM, Ouvrier R. Hereditary peripheral neuropathies of childhood: an overview for clinicians. *Neuromuscul Disord.* 2011;21:763-75. doi: 10.1016/j.nmd.2011.05.013.
21. De Gasperi R, Gama Sosa MA, Naumowicz Z, Hof PR, Notterpek L, Davis KL, et al. Peripheral myelin protein-22 is expressed in CNS myelin. *Transl Neurosci.* 2010;1:282-5. doi: 10.2478/v10134-010-0038-3.
22. Abrams CK. GJB1 Disorders: Charcot Marie Tooth Neuropathy (CMT1X) and Central Nervous System Phenotypes. In: *GeneReviews®*[Internet]. Seattle: University of Washington; 2020.
23. Paulson HL, Garbern JY, Hoban TF, Krajewski KM, Lewis RA, Fischbeck KH, et al. Transient central nervous system white matter abnormality in X-linked Charcot-Marie-Tooth disease. *Ann Neurol Off J Am Neurol Assoc Child Neurol Soc.* 2002;52:429-34. doi: 10.1002/ana.10305.
24. Ohsawa Y, Murakami T, Miyazaki Y, Shirabe T, Sunada Y. Peripheral myelin protein 22 is expressed in human central nervous system. *J Neurol Sci.* 2006;247:11-5.
25. Nicholson G, Corbett A. Slowing of central conduction in X-linked Charcot-Marie-Tooth neuropathy shown by brain stem auditory evoked responses. *J Neurol Neurosurg Psychiatry.* 1996;61:43-6.